



L.METGE

Homme de 71ans

Hypertendu

Douleur thoracique soudaine

ST-















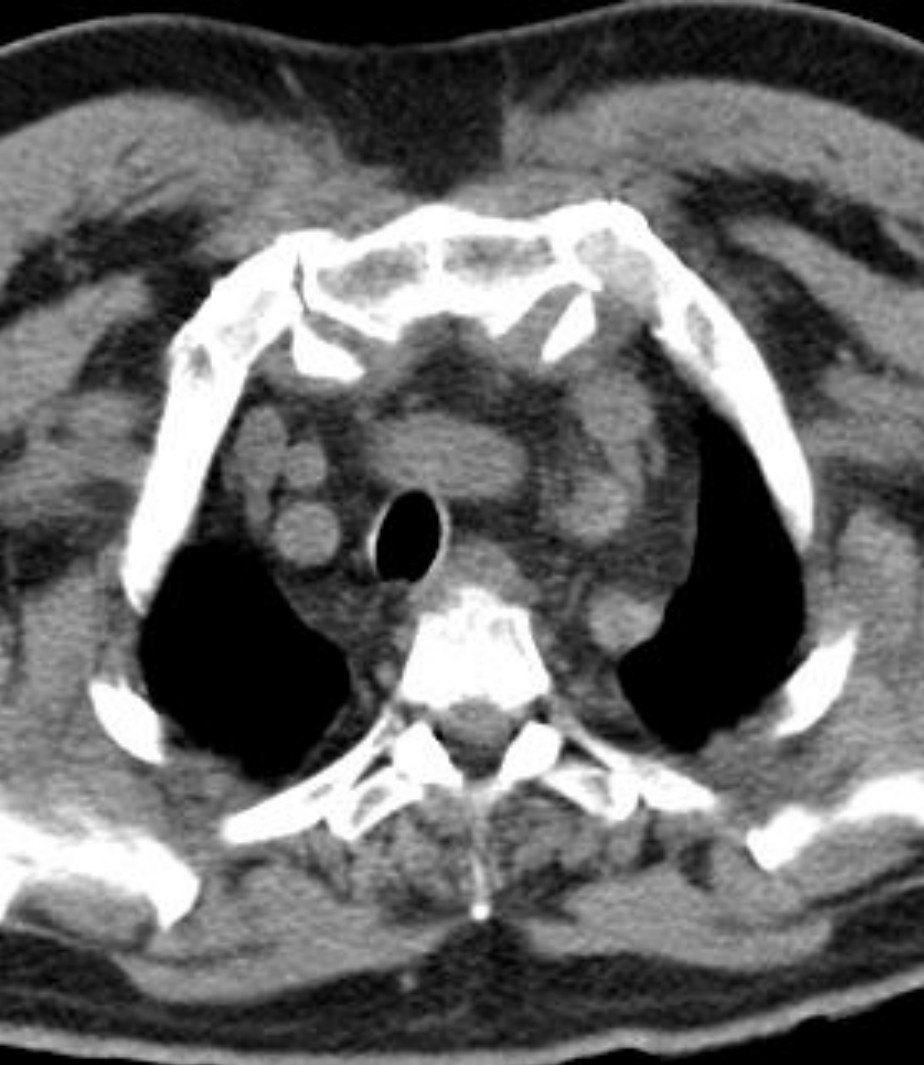

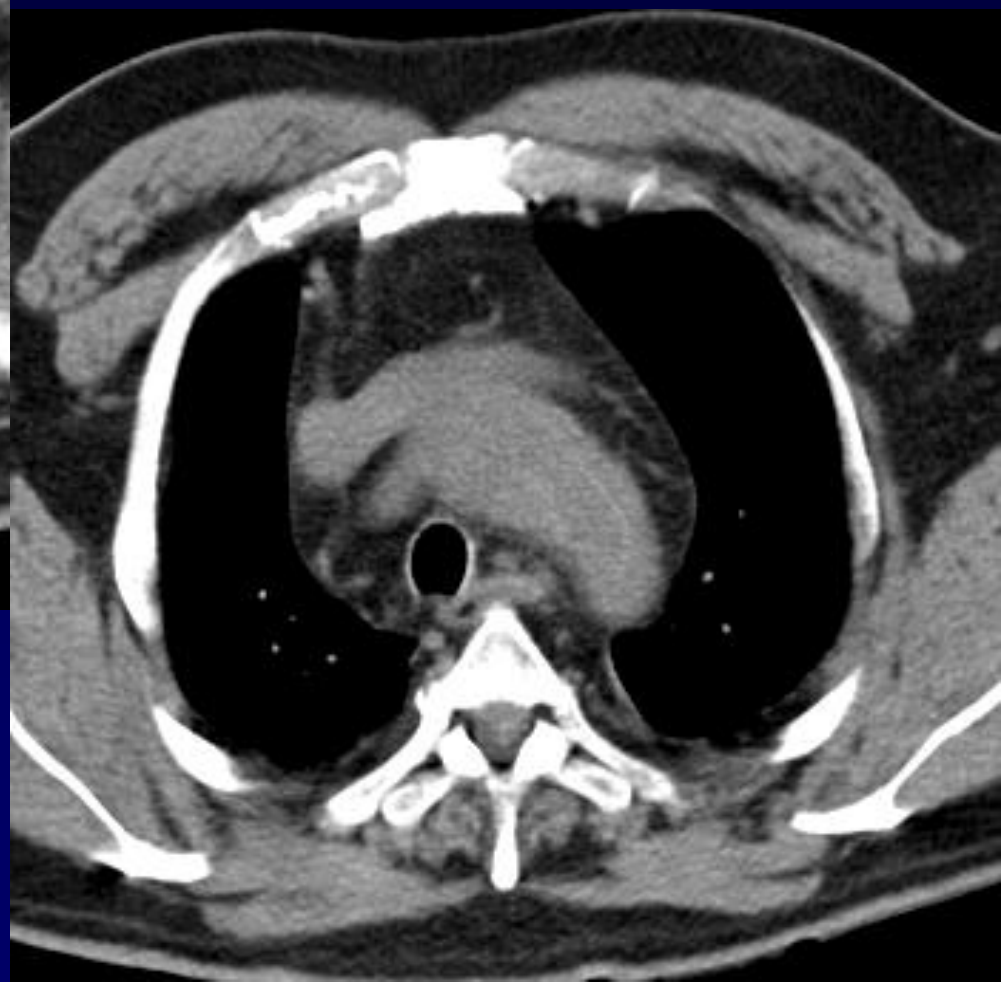

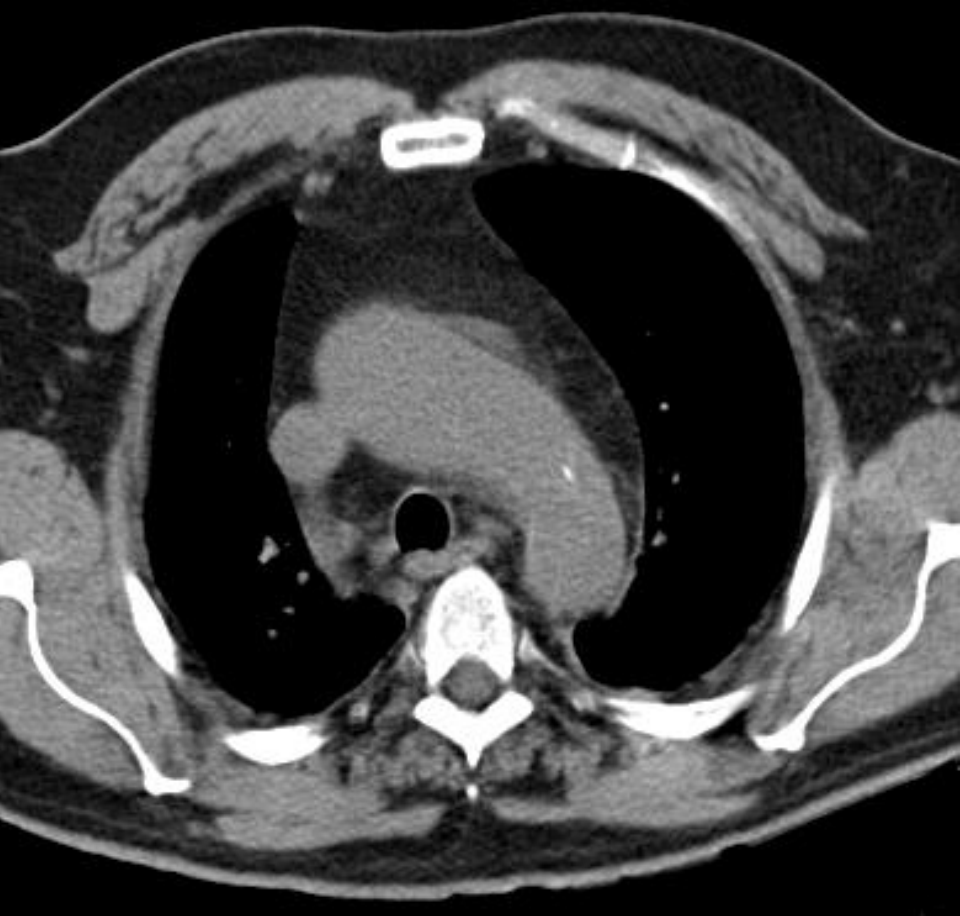

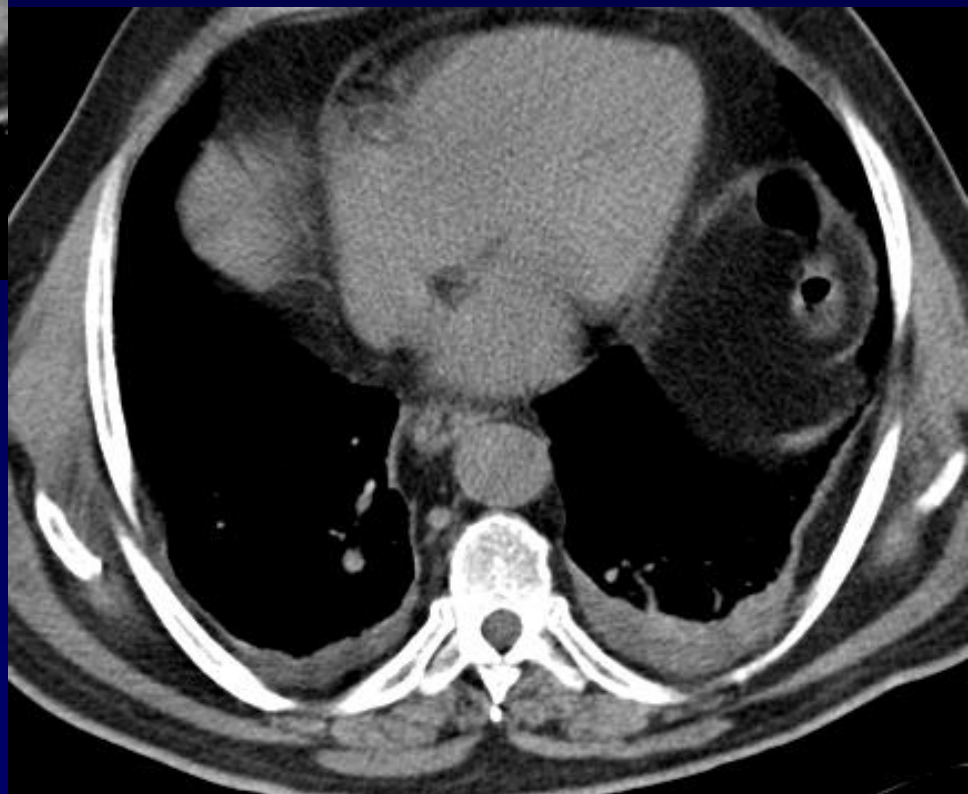

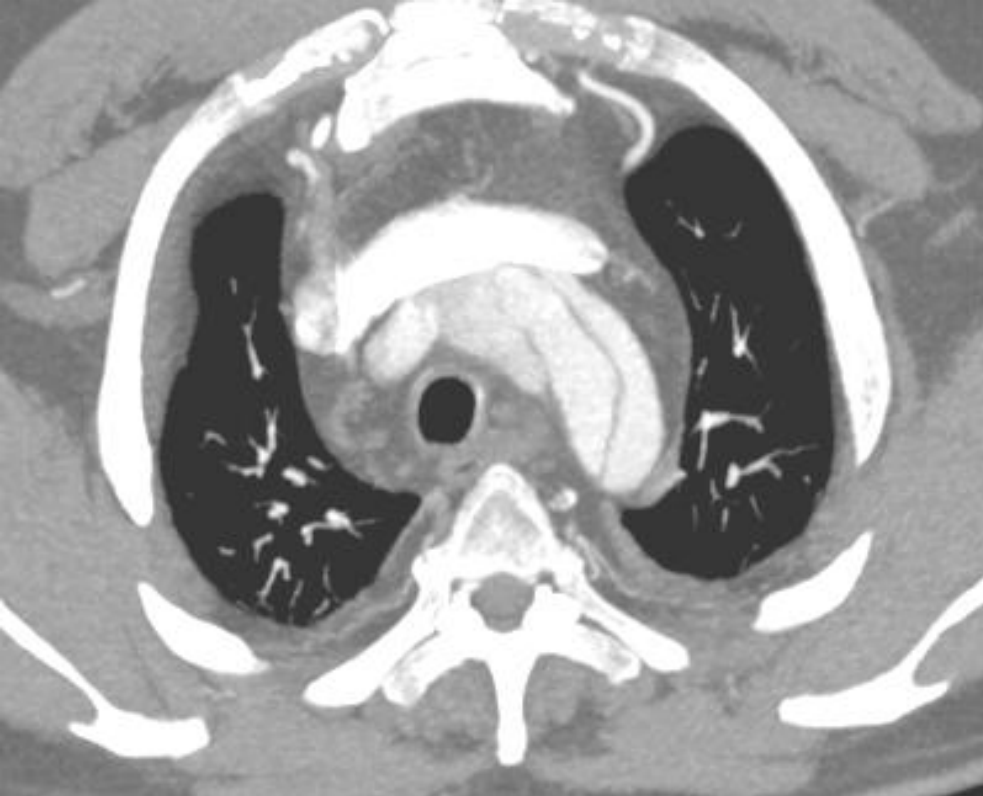

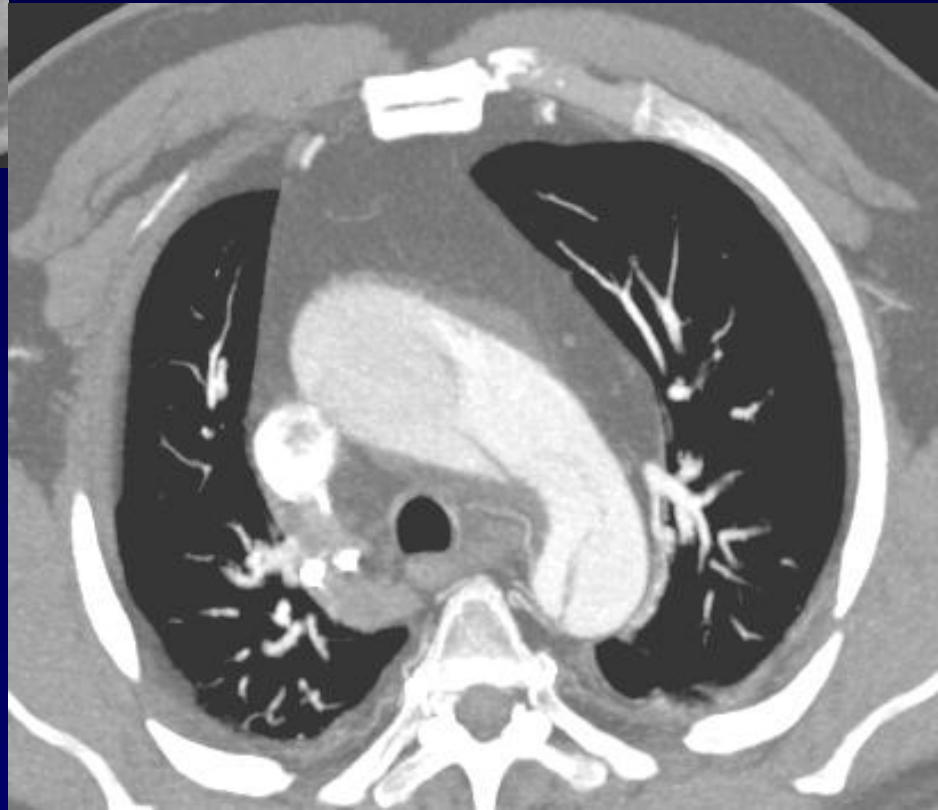

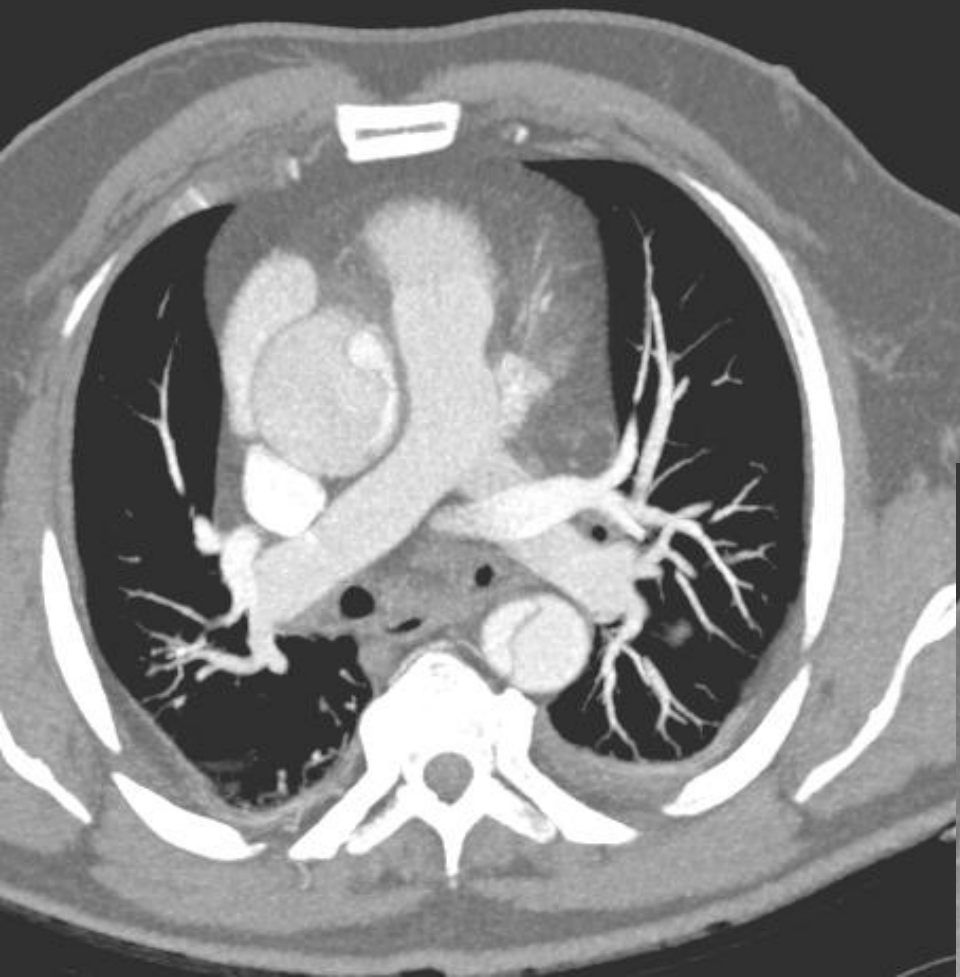

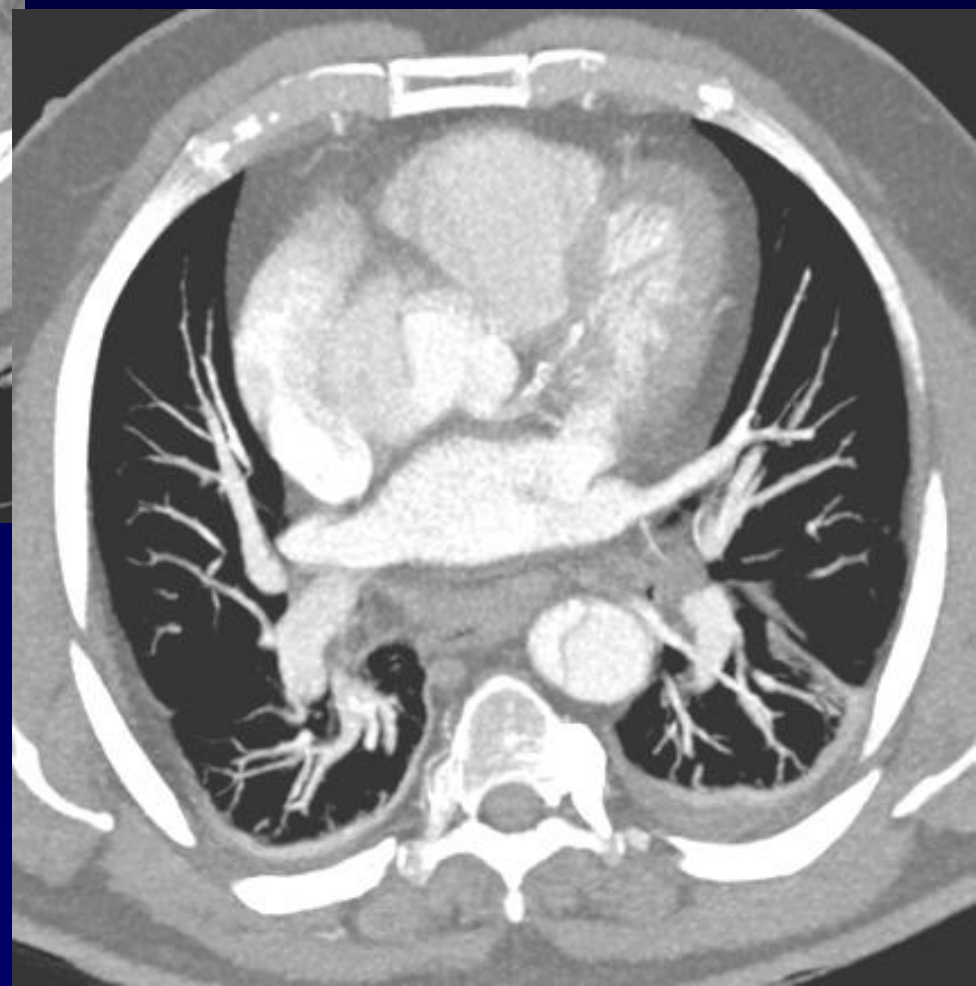

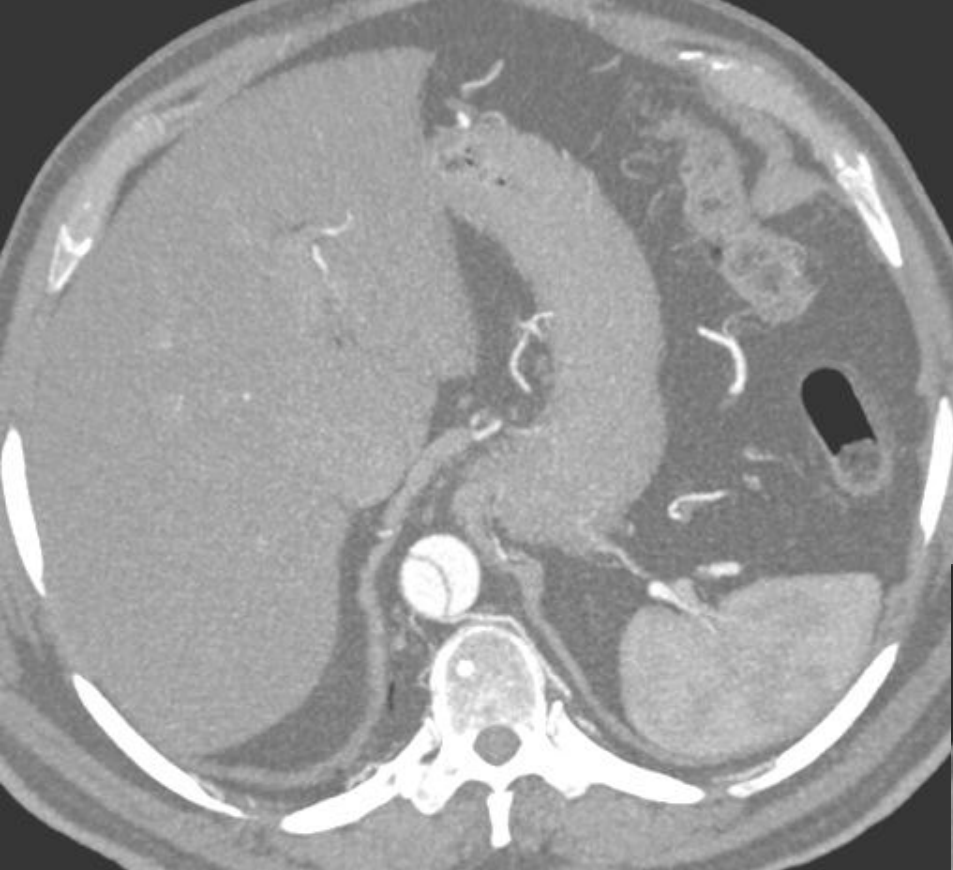

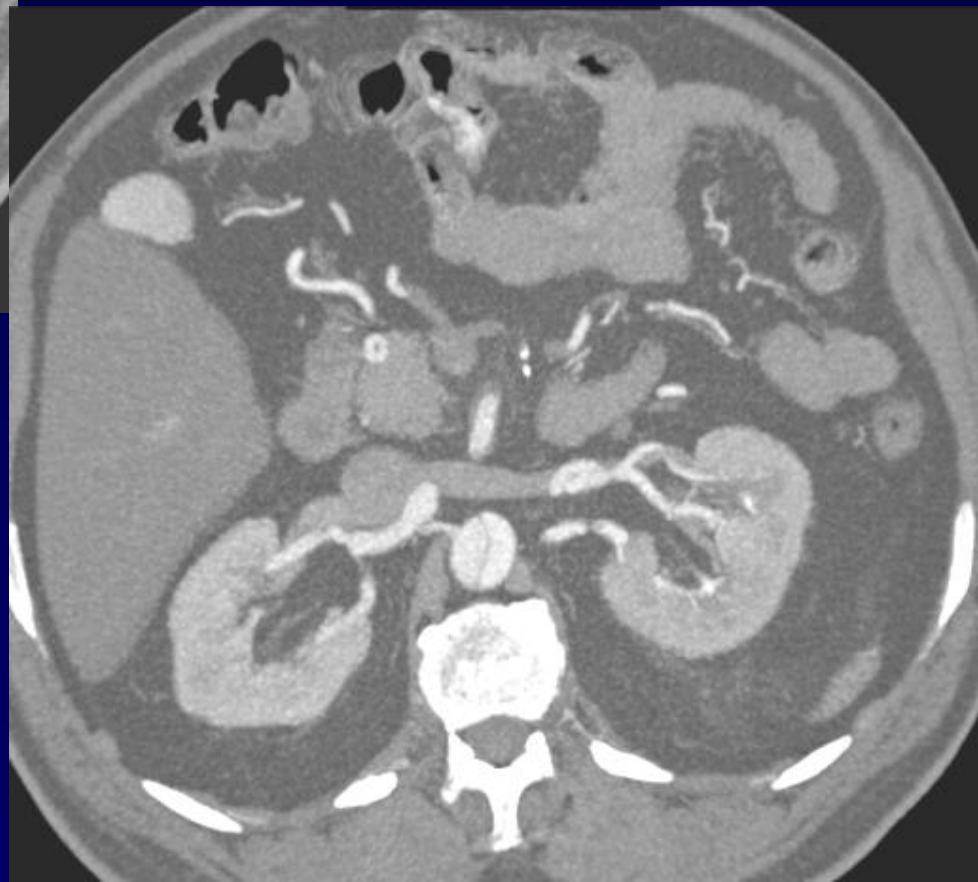

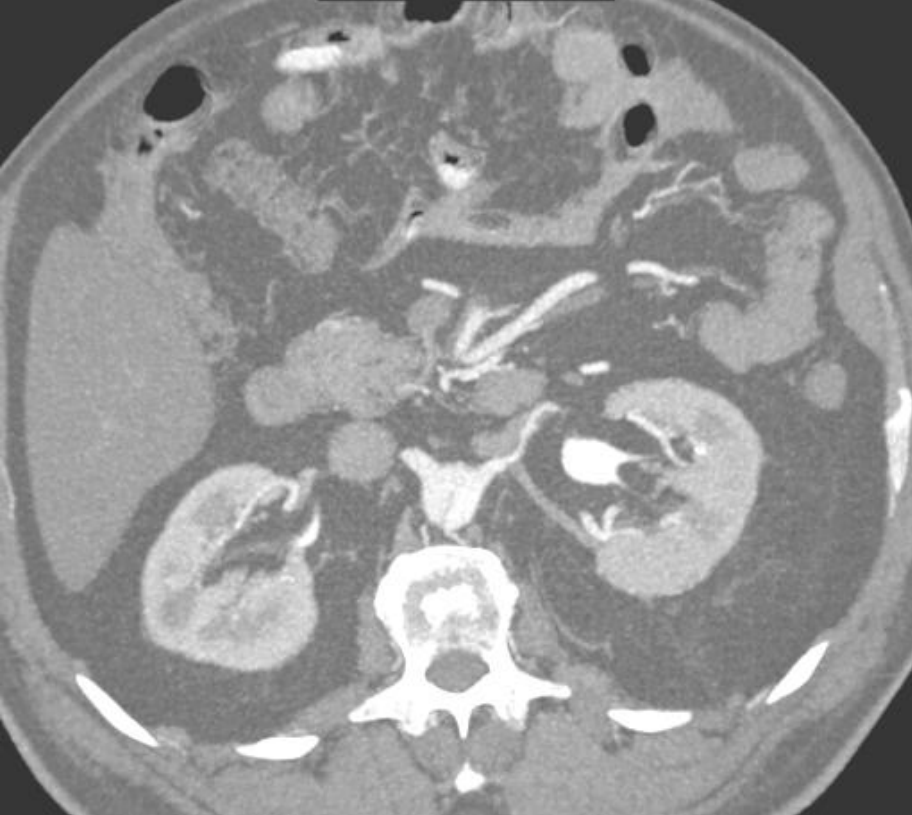

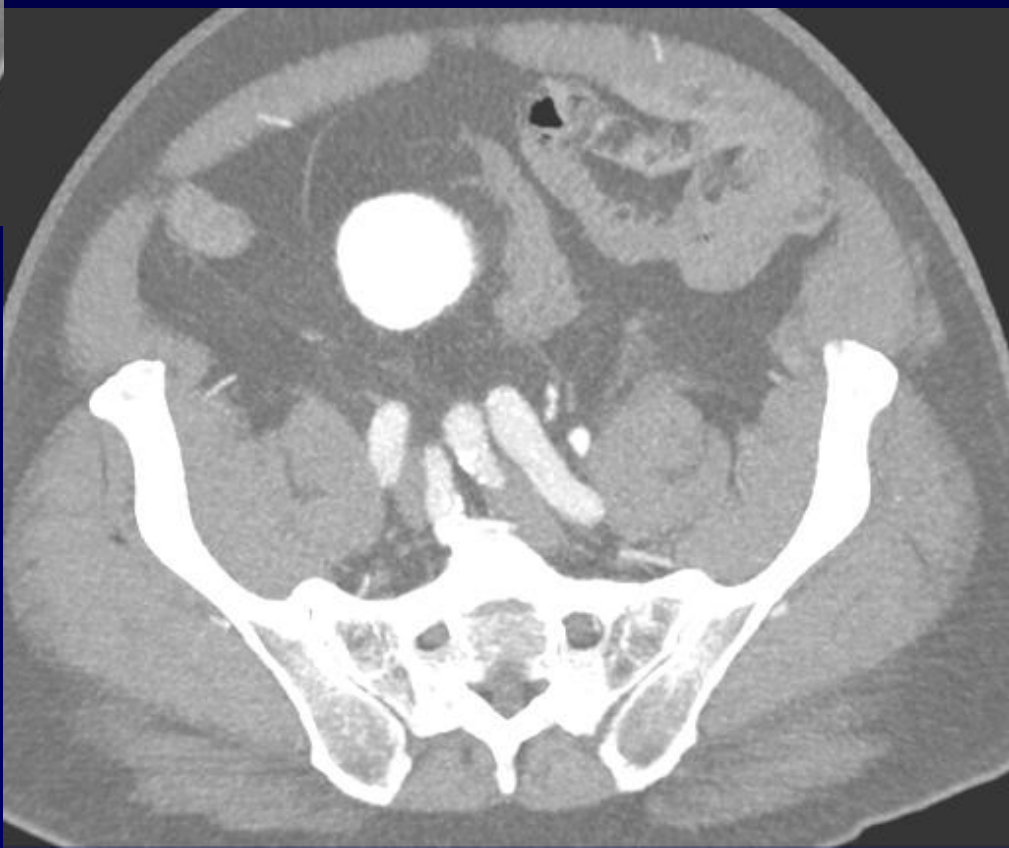

Diagnostic ?



Diagnostic

Dissection de l'aorte



Evolution-Discussion-Point fort

Exploration globale quelle que soit la symptomatologie d'appel.

Quand faut il synchroniser au rythme cardiaque ?

Quand faut il inclure l'exploration cardiaque et des artères pulmonaires ?